

Available online at www.sciencedirect.com



Autoimmunity Reviews 5 (2006) 132-135



www.elsevier.com/locate/autrev

# A short review of the pathogenesis of Sjögren's syndrome

Maggie J. Larché \*

Kennedy Institute of Rheumatology, Imperial College, 1 Aspenlea Road, London W6 8LH, United Kingdom

Available online 28 September 2005

# Abstract

Sjögren's syndrome can present in a heterogeneous manner with symptoms varying from systemic features such as unexplained fever, weight loss and neurological manifestations to the more typical symptoms of dry mucus membranes. There is discussion of the wide differential diagnosis, followed by a brief overview of the diagnosis, extraglandular manifestations and pathogenesis of primary Sjögren's syndrome.

© 2005 Elsevier B.V. All rights reserved.

Keywords: Primary Sjögren's syndrome; T and B cell activation; Epithelial cells; Apoptosis retroviruses

#### Contents

1.	Background	132
2.	Discussion.	133
Take	e-home messages	134
Refe	erences	134

#### 1. Background

In order to discuss the multitude of diagnostic possibilities, a case of a 26 year old Caucasian woman is described. The patient was originally from Australia, had been in the UK for 6 months following an overland trip through south-east Asia, and worked in the administration department of a hospital. She lived in a house with 14 other people, was a non-smoker and drank about 24 units of alcohol per week. She did not participate in illegal drug-taking.

Her presenting complaint was one of a 2 month history of a 'flu-like illness characterised by pharyngitis, rhinorrhoea, cough, sputum, wheeze, fevers and

\* Tel.: +44 208 383 4483.

E-mail address: Maggie.larche@imperial.ac.uk.

mouth ulcers; followed by a symmetrical polyarthritis affecting mainly her hands. Her arthritic symptoms were intermittent, always following a febrile illness each of which lasted for about 1 week. There was no other significant history relating to the presenting complaint. She had a past medical history of asthma and eczema, and her mother was taking methotrexate for rheumatoid arthritis.

Clinical examination revealed synovitis of her right 2nd and 3rd metacarpo-phalangeal joints (MCPJs) and her left 2nd MCPJ, a small aphthous ulcer on the lateral side of her tongue and a scattered polyphonic wheeze. She had no lymphadenopathy or hepatosplenomegaly, and the clinical examination was otherwise normal.

Investigations revealed a raised inflammatory response with an ESR of 58 mm/hr, CRP of 46g/dl,

normal lymphocytes and eosinophils, an anti-streptolysinO titre (ASOT) mildly elevated, negative parvovirus serology, and a weakly positive ANA but negative rheumatoid factor. In addition she had normal hand, feet and chest radiographs. Sputum culture revealed normal respiratory flora, and blood cultures were sterile.

On review 2 weeks later, she had deteriorated dramatically with a widespread active synovitis, ongoing fevers, pharyngitis and haemoptysis. Furthermore, she had lost nearly 5 kgs in weight. Once again, there was no evidence of lymphadenopathy or organomegaly on clinical examination. The differential diagnosis at this stage ranged from rheumatoid arthritis and other inflammatory arthritides, parvovirus-associated arthritis, post-streptococcal arthritis, to Churg-Strauss syndrome, Wegener's granulomatosis, tuberculosis and HIV. Investigations aimed at narrowing the differential included:

Investigation	Result	
Sputum ZN stain and culture	Negative ZN stain and culture	
for mycobacterium	after 12 weeks	
HIV1 and 2	Negative	
cANCA, anti-GBM	Negative	
AntiCCP antibodies	Negative	
High-resolution CT chest	Moderate left sided pleural	
	effusion and right sided	
	bronchiectasis (Fig. 1A)	
Pulmonary function tests	Mild restrictive defect with	
	reduced transfer factor (KCO)	
Bronchoscopy and	Non-contributory	
broncho-alveolar lavage		
Anti-Ro and La antibodies	Positive	
Lower lip biopsy	See Fig. 1B	
Schirmer's test	4 mm in 5 min	

#### 2. Discussion

This case highlighted a diagnostic conundrum with many potential diagnoses. The definitive diagnosis of primary Sjögren's syndrome (pSS) was reached through concordance with the American–European consensus group diagnostic criteria [1]: the patient had symptoms of dry eyes and a dry mouth daily for >3months with a positive Schirmer's test; positive Ro and La autoantibodies; and a minor salivary gland biopsy showing a focus score of >1.

Pulmonary involvement in Sjögren's syndrome is well documented with xerotrachea causing cough, lymphocytic interstitial pneumonitis (LIP) and pleural effusions due to serositis the most commonly reported [2,3]. Bronchiectasis is rarely associated with pSS. Other systemic manifestations of pSS include arthritis, renal tubular acidosis, haematological involvement

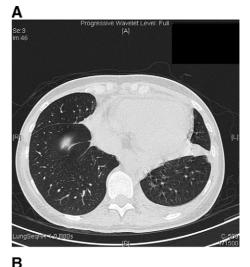

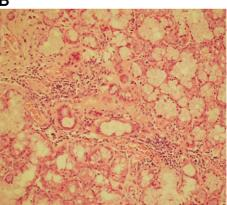

Fig. 1. A) CT scan of chest showing right sided pleural effusion and bronchiectatic changes in the left lung. B) Histology of lower lip salivary gland biopsy showing focal lymphocytic aggregates.

(such as auto-immune haemolytic anaemia), cryoglobulinaemia, cutaneous vasculitis and neurological involvement.

The pathology of pSS is not fully understood. There is an infiltration of both T and B lymphocytes in to the exocrine glands [4]. T cells are characterised by CD4+CD45RO+ve cells, which secrete IFNy and IL10 and are poorly proliferative [5,6]. In a mouse model of SS, the disease can be induced by adoptively transferring fodrin (a putative auto-antigen, involved in apoptosis)-stimulated CD4+ cells into normal syngeneic recipients [7]. A more recent study has determined the role of Id3 in the development of SS. Id3 is an early response gene involved in T cell receptor-mediated cell selection. Id3 knockout mice develop SS and adoptive transfer of Id3 knockout T cells caused SS in nonsusceptible mice [8]. Cytotoxic CD8+ CD103+ve T cells have been described to localise around epithelial cells and may contribute to the destruction or activation

process in Sjogren's syndrome with increased expression of Class II antigens, and Fas on epithelial cells in this disease [10]. That apoptosis is involved in the pathogenesis of Sjogren's syndrome is supported by Ro and La antibodies expressed on the surface of apoptotic cells which are found in the inflamed salivary glands [11] and this association of Ro and La antibodies with apoptotic cells may play a role in the pathogenesis of neonatal lupus and congenital heart block in children of mothers with pSS [12,13]. B lymphocytes account for up to 20% of the cells found in the salivary tissue. B cell activation leads to the production of autoantibodies and polyclonal hyper-gammaglobulinaemia characteristic of SS, and the B cell activation may account for the increased propensity of these patients to developing lymphomas [14]. BLyS (or BAFF) is a member of the TNF superfamily, and is involved in B cell maturation and survival. It is found at increased levels in serum, salivary tissue and synovial fluid of patients with pSS, and is expressed by T cells [15]. Moreover, BLyS transgenic mice display a phenotype similar to pSS or SLE [16]. These data together imply a role for T and B cell interaction in the pathogenesis of pSS.

A viral aetiology is suggested by several pieces of evidence: there is persistence of both CMV and EBV viral particles in the salivary glands of patients with Sjögren's syndrome [17]; retroviruses such as HIV and HTLVI can cause syndromes very similar to Sjögren's [18], and a transgenic mouse overexpressing the HTLV1 tax gene suffers from sialadenitis, suggesting that a single viral gene product can generate inflammation [19]. More recently, an association between SS and a human endogenous retrovirus (HERV-K113) allele has been described [20]. Furthermore in a small study of 7 patients with Sjögren's syndrome, treatment with zidovudine resulted in significant clinical improvement [21]. Molecular mimicry may also play a role: the La antibody shows sequence homology with the retroviral gag protein [22], while there is sequence homology with Ro and La and feline retroviruses [23].

## Take-home messages

 pSS is autoimmune disorder characterised clinically by salivary and lacrimal gland destruction and hypofunction; and a multitude of extraglandular manifestations including renal; pulmonary; neurological and haematological abnormalities; and an increased propensity to develop B cell lymphoma.

- The pathogenesis may involve the persistence of viral antigens in the salivary tissue; particularly the retro-viruses.
- Pathological findings involve infiltration of T and B cells of an activated memory phenotype, and destruction of the epithelial cells.
- Abnormal regulation of apoptosis may play a role in the activation of the infiltrating cells and of the epithelium.
- Anti-Ro and -La antibodies are useful in the diagnosis, and may be pathogenic.

## References

M.J. Larché / Autoimmunity Reviews 5 (2006) 132-135

- Vitali C, Bombardieri S, Jonsson R, Moutsopoulos HM, Alexander EL, Carsons SE, et al. Classification criteria for Sjogren's syndrome: a revised version of the European criteria proposed by the American–European Consensus Group. Ann Rheum Dis 2002;61(6):554–8.
- [2] Constantopoulos SH, Tsianos EV, Moutsopoulos HM. Pulmonary and gastrointestinal manifestations of Sjogren's syndrome. Rheum Dis Clin North Am 1992;18(3):617–35.
- [3] Papiris SA, Maniati M, Constantopoulos SH, Roussos C, Moutsopoulos HM, Skopouli FN. Lung involvement in primary Sjogren's syndrome is mainly related to the small airway disease. Ann Rheum Dis 1999;58(1):61–4.
- [4] Daniels TE. Salivary histopathology in diagnosis of Sjogren's syndrome. Scand J Rheumatol Suppl 1986;61:36–43.
- [5] Skopouli FN, Fox PC, Galanopoulou V, Atkinson JC, Jaff ES, Moutsopoulos HM. T cell subpopulations in the labial minor salivary gland histopathologic lesion of Sjogren's syndrome. J Rheumatol 1991;18(2):210–4.
- [6] Brookes SM, Cohen SB, Price EJ, Webb LM, Feldmann M, Maini RN, et al. T cell clones from a Sjogren's syndrome salivary gland biopsy produce high levels of IL-10. Clin Exp Immunol 1996;103(2):268–72.
- [7] Arakaki R, Ishimaru N, Saito I, Kobayashi M, Yasui N, Sumida T, et al. Development of autoimmune exocrinopathy resembling Sjogren's syndrome in adoptively transferred mice with autoreactive CD4+ T cells. Arthritis Rheum 2003;48(12):3603–9.
- [8] Li H, Dai M, Zhuang Y. A T cell intrinsic role of Id3 in a mouse model for primary Sjogren's syndrome. Immunity 2004;21(4): 551–60.
- [9] Fujihara T, Fujita H, Tsubota K, Saito K, Tsuzaka K, Abe T, et al. Preferential localization of CD8+ alpha E beta 7+ T cells around acinar epithelial cells with apoptosis in patients with Sjogren's syndrome. J Immunol 1999;163(4):2226–35.
- [10] Patel YI, McHugh NJ. Apoptosis-new clues to the pathogenesis of Sjogren's syndrome? Rheumatology (Oxford) 2000;39(2): 119–21.
- [11] McArthur C, Wang Y, Veno P, Zhang J, Fiorella R. Intracellular trafficking surface expression of SS-A (Ro), SS-B (La), poly(ADP-ribose) polymerase and alpha-fodrin autoantigens during apoptosis in human salivary gland cells induced by tumour necrosis factor-alpha. Arch Oral Biol 2002;47(6):443–8.
- [12] Clancy RM, Kapur RP, Molad Y, Askanase AD, Buyon JP. Immunohistologic evidence supports apoptosis, IgG deposition, and novel macrophage/fibroblast crosstalk in the pathologic cascade leading to congenital heart block. Arthritis Rheum 2004;50(1):173–82.

- [13] Tran HB, Macardle PJ, Hiscock J, Cavill D, Bradley J, Buyon JP, et al. Anti-La/SSB antibodies transported across the placenta bind apoptotic cells in fetal organs targeted in neonatal lupus. Arthritis Rheum 2002;46(6):1572–9.
- [14] Masaki Y, Sugai S. Lymphoproliferative disorders in Sjogren's syndrome. Autoimmun Rev 2004;3(3):175–82.
- [15] Lavie F, Miceli-Richard C, Quillard J, Roux S, Leclerc P, Mariette X. Expression of BAFF (BLyS) in T cells infiltrating labial salivary glands from patients with Sjogren's syndrome. J Pathol 2004;202(4):496–502.
- [16] Groom J, Kalled SL, Cutler AH, Olson C, Woodcock SA, Schneider P, et al. Association of BAFF/BLyS overexpression and altered B cell differentiation with Sjogren's syndrome. J Clin Invest 2002;109(1):59–68.
- [17] Willoughby CE, Baker K, Kaye SB, Carey P, O'Donnell N, Field A, et al. Epstein-Barr virus (types 1 and 2) in the tear film in Sjogren's syndrome and HIV infection. J Med Virol 2002; 68(3):378-83.
- [18] Venables PJ, Rigby SP. Viruses in the etiopathogenesis of Sjogren's syndrome. J Rheumatol Suppl 1997;50:3-5.
- [19] Kannagi M, Shida H, Igarashi H, Kuruma K, Murai H, Aono Y, et al. Target epitope in the Tax protein of human T-cell

leukemia virus type I recognized by class I major histocompatibility complex-restricted cytotoxic T cells. J Virol 1992; 66(5):2928–33.

- [20] Moyes D, Martin A, Sawcer S, Temperton N, Griffiths D, Venables P. The distribution of the endogenous retroviruses HERV-K113 and-K115 in health and disease: HERV-K113 as a novel risk factor for Sjogrens syndrome. Rheumatology (Oxford) 2005;44(Supplement 1):i133.
- [21] Steinfeld SD, Demols P, Van Vooren JP, Cogan E, Appelboom T. Zidovudine in primary Sjogren's syndrome. Heumatology (Oxford) 1999;38(9):814–7.
- [22] Kohsaka H, Yamamoto K, Fujii H, Miura H, Miyasaka N, Nishioka K, et al. Fine epitope mapping of the human SS-B/ La protein. Identification of a distinct autoepitope homologous to a viral gag polyprotein. J Clin Invest 1990;85(5):1566-74.
- [23] Hishikawa T, Ogasawara H, Kaneko H, Shirasawa T, Matsuura Y, Sekigawa I, et al. Detection of antibodies to a recombinant gag protein derived from human endogenous retrovirus clone 4-1 in autoimmune diseases. Viral Immunol 1997;10(3):137–47.

# Clinical HLA, and small bowel immunohistochemical features of children with positive serum antiendomysium antibodies and architecturally normal small intestinal mucosa.

Antiendomysium antibodies have a high sensitivity and specificity for celiac disease. A small percentage of subjects positive for these antibodies have a small intestinal mucosa hitherto considered normal. Paparo F. et al. (Am J Gastroenterol 2005;100:2294–8) conducted this study in order to characterize the clinical, serological, immunogenetic, and immunohistological features of these subjects. From 409 patients who were positive for celiac-related antibodies, the authors selected 24 (5.9%) patients who had normal small intestinal mucosa. One hundred age-matched celiac patients with a "flat" small intestinal mucosa, and 50 age-matched nonceliac children were also studied. Eleven (45.8%) of the 24 patients had a distinct infiltrate pattern, i.e., an increase in CD3+ intraepithelial lymphocytes (>2SD of the nonceliac group), whereas 17 (70.8%) had a higher density of intraepithelial gammadelta+ cells. In 17 (70.8%) patients, the number of lamina propria CD25+ cells was increased and/or the expression of ICAM-1 and crypt HLA-DR was enhanced. The authors conclude that most of the patients with serum antiendomysium antibodies and normal jejunal histology showed immunohistochemical signs of immune activation in the epithelium, lamina propria, and crypts. They recommend that such patients be monitored to assess their progress and to determine whether they need a gluten-free diet.

# Neuropsychologic functioning and health status in systemic lupus erythematosus: Does ethnicity matter?

Despite increased severity of lupus in blacks, including more frequent neuropsychiatric manifestations, there is sparse data on neuropsychlogic function in black patients with lupus. Doninger NA. et al. (J Clin Rheumatol 2005;11:250–56)examined neuropsychologic functioning and health-related variables among blacks (n = 34) and whites (n = 14) fulfilling ACR criteria for SLE. Blacks and whites performed comparably on measures of verbal and visual memory, working memory, and motor speed after controlling for estimates of premorbid cognitive ability. Black trended towards poorer performance on specific attention/processing speed measures. Pain, fatigue, depression, anxiety, physical and emotional well-being were unrelated to ethnicity. Ethnicity-related differences in overall damage, noncognitive neuropsychiatric manifestations, and prevalence of nephritis revealed greater severity among blacks. Blacks evidencing lower premorbid ability may be at greater vulnerability for poorer functional outcomes (e.g., coping skills, medical compliance and employment) if they experience disease-related cognitive dysfunction.